### **Original Article**

# Genotoxicity and Histopathology Effects of *Melissa officinalis* Aqueous Extract on the Blood and Vital Tissues of *Oncorhynchus mykiss* Fish

Mitra Jafarpour<sup>1</sup>, Amir Amniat-Talab<sup>\*2</sup>, Ali Nekuie-Fard<sup>3</sup>

Received: 03.09.2018

Accepted: 23.10.2018

### ABSTRACT

**Background:** This study was conducted to investigate both the genotoxicity effects of *M. officinalis* aqueous extract on blood cells and the pathologic changes in the renal, cardiac and splenic tissues of *Oncorhynchus mykiss*.

**Methods:** 300 fish (*Oncorhynchus mykiss*) were divided randomly into three groups (N=100 each), consisting of group, 1 (control), and groups 2 and 3 (experimental), which received 450 mg/kg and 1350 mg/kg of body weight the aqueous extract *of M. officinalis*, respectively. The fish were fed for 30 days, with the experimental groups given three treatments. Micronuclei test and comet assay were used to identify the histopathological damages, simultaneously.

**Results:** We found significantly more micronuclei (33%) in erythrocytes of group 3 than those in group 2 (5%; p<0.05). Similarly, the results of comet assay were consistent with those obtained for the micronuclei test. The recorded DNA damages to erythrocytes was significantly higher in group 3 (35.75%) compared to that for group 2 (7.15%; p<0.05). The pathologic findings in the spleen, kidneys and heart tissues together with those obtained from the micronuclei test and comet assay confirmed the tissue and DNA damages after exposure to the extract. Abundant and severe cystic and atrophic glomeruli, renal tubular degeneration, hemorrhage and focal lymphocytic inflammation in heart, and increased melanomacrophage centers in the kidneys and spleen were observed at significantly higher frequency in group 3 than those in group 2 (p<0.05).

**Conclusion:** The findings of this study demonstrated that the extract of *M. officinalis* at doses higher than 450 mg/kg per body weight caused toxic effects with severe tissue and DNA damages in *O. mykiss* fish.

Keywords: Genotoxicity, Melissa Officinalis, Oncorhynchus Mykiss, Pathologic Alterations.

#### IJT 2018 (6): 13-18

#### **INTRODUCTION**

Nearly, 60-80% of the population worldwide traditionally use herbal medicines as remedies for various ailments [1]. Melissa officinalis (a.k.a. lemon balm) is considered an old plant, belonging to Lamiaceae family, an endemic herb in the Mediterranean region, south Europe, west Asia and tropical countries. The most common therapeutic application of the *M. officinalis* is for its antioxidant, spasmolytic, carminative, antibacterial, antiviral and properties. anti-inflammatory Specifically, the antioxidant properties are thought to be mainly through the phenolic and flavonoid components that serve to reduce the cellular oxidative stress [2,3]. The aqueous or ethanolic extract of the leaves and stems is also used traditionally as a remedy for headache, epilepsy, hyperthyroidism and fever [4-6].

Some plants may have toxic ingredients and pose direct or indirect harmful effect to cells and their genome [2]. Medicinal plants with toxicity to fish may enter the human body through food chains or as herbal drugs, thus may pose challenges to human health and safety [7]. Recently, it has been determined that many plants that are used traditionally as foods, may have cytotoxic, mutagenic and genotoxic effects. Generally, genotoxic tests are performed to determine the ability of specific plants to interact with DNA and to alter the hereditary characteristics of the cells through mutations. Also, plants may interact or combine with drugs, resulting in harmful effects to human organs. The properties of some herbal drugs have not yet been fully understood, thus there remain concerns about their toxicity and safety in humans and animals [1]. Upon a careful review of literature, there was no published evidence on the genotoxicity of M. officinalis on the erythrocytes and kidneys, renal, cardiac and splenic tissues of O. mvkiss fish. However; one study has reported that gills are more sensitive to DNA damages than other tissues in fish [8]. The purpose of this study was to investigate the possible histological damages to the cells and organs in O. mykiss fish after exposure to the extract of *M. officinalis*.

### **MATERIALS AND METHODS**

### Sample Collection

This study was performed in the pools of Berkeh Tala-ee farm in Urmia, Iran. Rainbow trout fish (N=300) with average weight of  $85\pm5$  g was used in three test

\*Corresponding Author: Amir Amniat-Talab E-mail: a.amniattalab@iaurmia.ac.ir

<sup>1.</sup> Department of Biology, Urmia Branch, Islamic Azad University. Urmia, Iran.

<sup>2.</sup> Department of Pathology, Veterinary Faculty, Urmia Branch, Islamic Azad University. Urmia, Iran.

<sup>3.</sup> PhD of Aquatic Animals Hygiene and Diseases, National Artemia Research Center, (AREEO). Urmia, Iran.

### Iranian Journal of Toxicology

groups (N=100, each) as follows: group 1: no extract given; group 2: 450 mg/kg body weight (BW) of the extract; and group 3: 1350 mg/kg BW of the extract. The experimental fish in each group were treated with one initial dose and two subsequent treatments. The fish were fed for 30 days with diets containing aqueous extract of *M. officinalis* (450 or 1350 mg/kg BW) daily at water temperature  $13^{\circ}$ C with a water circulating system [9]. All fish were kept in pools  $(1.5 \times 10 \times 0.8 \text{ m})$  with the water circulating at 3 liter per second.

# **Preparation of M. Officinalis Extract**

Upon collection of *M. officinalis* from the academic botanist at Urmia University, Urmia, Iran, the leaves and stems were dried for 3 days by air circulation at 40°C. One hundred grams of the dried and powdered material was thoroughly mixed in one liter of distilled water for 10 minutes. The mixture was then filtered twice (paper filter) and the solution was lyophilized. Two doses of the aqueous extract (450 and 1350 mg/kg) were considered appropriate for the experiments [6,10,11].

### Micronucleus Test and Comet Assay

For the micronucleus test, blood samples were withdrawn by puncturing the vein in the fish tail or taking peripheral blood smears after 30 days into the study, using heparinized syringes. The blood smears were fixed in absolute methanol for 10 minutes and stained with 5% Gimsa. The red blood cells were visualized under light microscopy ( $\times 40 \& \times 100$ ) and the micronuclei were counted and examined for structural damages. Also, the stained smears were evaluated under light microscopy (Nikon ECLIPSE-50i, Japan) to identify the abnormal erythrocytes and the micronuclei, using the established micronucleus test and comet assay [12]. These are sensitive methods to determine the genotoxicity of chemicals used widely in the industry and agriculture [7,13].

Briefly, 10 µl of each blood sample was diluted in one liter of 5% bovine serum albumin (BSA) and mixed with 120 µl of 0.5% agarose at 37°C. This was coated on the slide and refrigerated for one hour. The slides were immersed in the lysis buffer containing NaOH, sodium lauryl sarcosinae, Triton X100, DMSO, NaCl, EDTA and Tris. Following the lysis process, slides were incubated for 20 minutes in NaOH and EDTA buffer (pH>13) to denature the DNA. The slides were then subjected to electrophoresis (25 V, 300 mA) for 20 minutes. The slides were stained by ethidium bromide (0.02 mg/ml) [12] and 100 nuclei were analyzed. Red blood cell count was performed from the blood smears and photomicrographs were taken under florescence microscopy (Olympus BX51, Japan). Also, one hundred erythrocytes were counted in each blood smear for all 100 fish in each group and the percentage of damaged versus intact DNA was determined [14]. The photomicrographs were processed and filtered by Image 1.46 software (Bethesda, USA) for accurate J determination of the erythrocytes with damaged DNA.

# Pathologic Procedures for Tissues from Kidneys, Heart and Spleen

For pathological evaluation of the kidneys, heart and spleen, 30 fish in each group were selected randomly. After necropsy and tissue sampling, the collected tissues were placed in 10% buffered formalin as the fixative solution. The fixed tissues were processed by a processor (Leica TP1020; Nussloch, Germany) for dehydration, clearing and infiltration followed by preparing paraffin blocks and cutting sections by a rotary microtome (Leica RM2125 RTS; Nussloch, Germany) in 5µm thickness. Finally, the sections were stained by hematoxyline and eosin. The histopathologic study of the stained tissue sections was performed under light microscopy (Olympus CX 23, Japan). Ordinal grading of the histopathologic lesions was identified as absent (0), mild (+), moderate (++) and severe (+++) based on an established method [15].

### Statistical Analysis

In this study, the data were analyzed by SPSS, version 19 software. Chi-square test was used followed by Bonferroni's post-hoc comparisons test to analyze the data. A  $P \leq 0.05$  was considered significant throughout the statistical analyses. Ethical considerations in this study were based on the approved national protocol for animal care and research.

# RESULTS

# Micronuceli Test

The results of microscopic evaluation for presence of micronuclei in erythrocytes are presented in Table 1. The highest frequency of micronuclei presence in the erythrocytes was 33% in group 3 compared with 17% in group 2 (17%) and 0% in control group. Figure 1 represents the erythrocytes of and the micronuclei. *Genotoxicity Tests* 

The evaluation of the fish blood smears by fluorescence microscopy revealed that DNA damages in the RBCs of group 3 were more severe and frequent than those for group 2. No DNA damages were observed in the RBC's of the control group. The results of comet assays are presented in Table 2 and Figure 2.

# Histopathologic Findings

The highest and lowest percentages of erythrocyte micronuclei were recorded for groups 2 and 3 at %5 and %33, respectively, but micronuclei were not observed in the control group. The histopathologic lesions detected in the three groups are presented in Table 3. The severity of the lesions in the kidneys, heart and spleen were mild in group 2 and severe in group 3. The observed pathologic lesions found in the evaluated tissue sections were as follows. *Kidneys:* cystic and atrophic glomeruli, abundant melanomacrophage centers and tubular degenerations were observed (Figure 3).

#### Genotoxicity and Histopathology of Melissa officinalis...

Iranian Journal of Toxicology

Melanomacrophage centers are aggregates of highly pigmented phagocytes, found primarily in the head, kidney and spleen, and occasionally the liver of many vertebrate species. *Heart:* nuclear pyknosis, hemorrhage and lymphocytic infiltration were observed (Figure 4). *Spleen:* The most notable changes observed were increased number of melanomacrophage centers (Figure 5)

Table 1. Comparison of the pr	resence of micronuclei i	n O. mykiss fish.
-------------------------------	--------------------------	-------------------

Groups	Total number of slides evaluated	Micronuclei (+)	Micronuclei (-)	<i>P</i> -value
(1) Control Group	100	0	100	
(2) <i>M. officinalis</i> (450 mg/kg, BW)	100	5	95	0.041
(3) <i>M. officinalis</i> (1350 mg/kg, BW)	100	33	67	

BW = Body weight

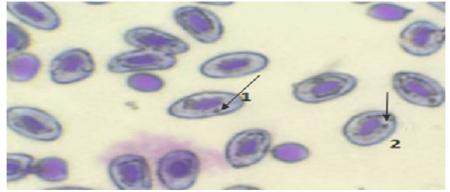

Figure 1. Erythrocytes of O. mykiss containing micronuclei (arrows) in group 2 (Gimsa, ×400).

Character	Blood smear	RBC Count in smear	Group 1 Control	Group 2 450 mg/kg	Group 3 1350 mg/kg	<i>P</i> -value
Undamaged DNA (Head)	100	100	100	92.85	64.25	0.061
Damaged DNA (Tail)	100	100	0.0	7.15	35.75	0.047*

Table 2. Results of comet assay in two experimental groups compared to the control group.

Figure 2. Photomicrographs of comet assay under florescence microscopy. (a): No comet was observed in the erythrocytes of the control group. (b): DNA damage (tail) as comet. Arrows indicate aggregation of tail DNA in erythrocytes of group 2 shown in white color in the inset figure, and green color in the main figure (450 mg/kg). (c): Tail DNA with higher density (*arrows*) in group 3 (1350 mg/kg) than in group 2. Mag. ×100.

 $<sup>\</sup>begin{bmatrix} \mathbf{C} \\ \mathbf{C}$ 

Table 3. Pathologic changes caused by <i>M. officinalis</i> aqueous extract in tissues of <i>O. mykiss</i> .					
Tissue	lesion	Group 1	Group 2	Group 3	<i>P</i> -value
		Controls	450 mg/kg	1350 mg/kg	<0.05
	Cystic and atrophic glomeruli		13	69	0.044
Kidney	Melanomacrophage centers	100	22	84	0.039
	Tubular degeneration		13	68	0.048
	Pyknosis		15	22	0.05
Heart	Hemorrhage	100	8	46	0.028
	Focal lymphocytic inflammation		5	64	0.036
Spleen	Melanomacrophage centers	100	24	88	0.040
		b d			

Figure 3. (a): kidney of the control group with normal glomerulus (*asterisk*) and a few number of melanomacrophage centers (*arrow*). (b): Cystic and atrophied glomeruli (*thick arrow*) with melanomacrophage centers (*arrow*) more than control group in renal parenchyma of group 3 (1350 mg/kg extract). (c): Tubular hydropic degeneration (arrowhead) and presence of many melanomacrophage centers (*arrow*) in group 3 (1350 mg/kg extract) compared to other groups. (d): Normal glomeruli (*asterisks*) and tubules with increase of melanomacrophage centers (*arrow*) in group 2 (450 mg/kg extract) compared to control group. H&E stained; mag. ×400.

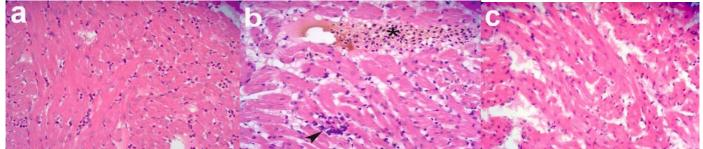

**Figure 4. (a):** Heart tissue of the control group without pyknosis or hemorrhage in cardiac myocytes. (b): Presence of local hemorrhage (*asterisk*) and focal infiltration of lymphocytic inflammatory cells (*arrowhead*) between cardiac myocytes in group 3 (1350 mg/kg, extract). (c): Normal heart tissue similar to control group, without hemorrhage or inflammation in group 2 (450 mg/kg, extract). H&E stained; mag. ×400.

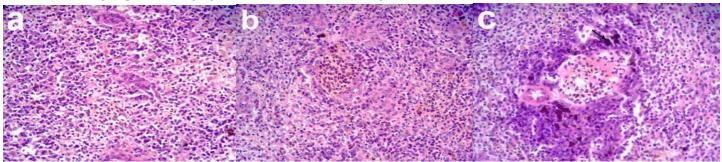

**Figure 5. (a):** Normal structure of spleen in control group. **(b):** Spleen of group 2 (450 mg/kg extract) with normal structure of white and red pulp similar to control group. **(c):** Prominent increase of melanomacrophage centers (arrow) in splenic parenchyma of group 3 (1350 mg/kg extract) compared to group 2 (450 mg/kg extract). H & E stained; ×400.

# DISCUSSION

Initially, herbal products that are derived from medicinal plants were thought to have no adverse and toxic effects. Nevertheless, the results of Singh et al. [7] indicated that some of the products of medicinal plants have genotoxic and mutagenic properties; therefore, they should be used cautiously. For instance, if the extract of J. gossypifolia is used in high doses, it will have genotoxic effects [7]. These authors have suggested that the toxic effects of J. gossypifolia can be detected in the crude extract [7]. Also, the oral consumption of the extract from M. officinalis at high doses has caused pathologic changes in the liver and kidneys of mice [11]. Arguments in support of the toxicity and pathologic effects of the extract involve reduction or inhibition of the antioxidant activity of enzymes that scavenge free radicals [11]. In fact, some of the ingredients of medicinal plants, such as quercetien and narinjeninare, are able to cause cellular damages by inhibiting the activity of cytochrome enzymes (CYP1A1 and CYP3A4) [11].

### Genotoxic & Tissue Damage

In our study, we discovered that the oral administration of *M. officinalis* extract at high dosage caused significant genotoxic effect on the erythrocytes of the fish treated with 1350 mg/kg (group 3) compared with 450 mg/kg of the same extract. Our results (Tables 1, 2) demonstrated that the extract at dosages higher than 450 mg/kg caused more genotoxic damage in fish than did the lower doses. These findings are consistent with those reported by Namjoo et al. in mice [11]. Consistent with our findings, another study has also reported that the extract of Althaea officinalis, if added to the diet of common carp fish in dosages higher than 5000 mg/kg, had toxic effects on the biochemical indices of blood in the fish. However, the study reported no adverse effects for doses of the extract below 5000 mg/kg in fish exposed to Aoramonas hydrophila infection [16,17]. With respect to the dose-relationship, we had similar findings for the pathologic effects of M. officinalis extract on the fish liver, comparing the response observed in group 2 versus group 3 (450 mg/kg Vs 1350 mg/kg, extract). The fish in group 3 exhibited more serious damages, such as hemorrhage, fatty changes, necrosis and lymphocytic infiltration in the liver than those in group 2 [18].

# Inflammatory Effect

In this study, microscopic results from the tissue sections showed that in group 3 melanomacrophage centers were more abundant than those observed for group 2. Notably, these changes were rarely present in the control group. Increase in melanomacrophage centers may be due to the deposition of exogenous or endogenous materials secondary to the toxic and/or inflammatory effects of *M. officinalis* extract at high doses [19,20].

### **Renal, Hepatic & Intestinal Lesions**

Renal pathologic changes, such as cystic and atrophic glomeruli, increased melanomacrophage centers and tubular degeneration were seen in group 3 more severely than those in group 2. The epithelia of renal tubules play an important role in the excretion of ions, pollutants and antibiotics [19]. This study found that high and toxic doses of *M. officinalis* extract were able to cause degenerative and necrotic lesions in renal tubules of fish. Results of a research on the evaluation of toxic and pharmacokinetic properties of the aqueous extract of Rosmary (Rosmarinus officinalis) in Cyprinus carpio fish identified 1,8-Cineole as the most important toxic ingredient of *Rosmarinus officinalis*. This ingredient has caused dose-dependent pathological changes in the liver, kidneys and intestinal tissues [21]. The study found that the fish showed more severe pathologic changes in the liver, kidneys and intestine if they were fed more than 40 ml extract per 100 g of their feed, compared to those that were fed 20 ml of the same extract. The pathological findings reported by that study [21] included nuclear pyknosis and cellular degeneration in the liver ( $\geq 20$  ml extract) compared to abundant cytoplasmic clear vacuoles and renal tubular necrosis ( $\geq 40$  ml extract). Based on the results of the above study, oral feeding of the fish (Cyprinus carpio) with high doses of Rosmarinus officinalis aqueous extract leads to hepatic and renal lesions [20]. The renal pathological findings observed in our study associated with high doses of M. officinalis were consistent with those reported by Zoral et al. [21] except for the tubular necrosis that was not observed in our study and the tubular degenerative lesions were less severe.

#### Comet Assay

Comet assay is preferred over other methods for the detection of DNA damages in heterogeneous cell population and its sensitivity even at low DNA concentrations [22]. The simultaneous use of micronuclei test and comet assay has been successful previously in the evaluation of the genotoxic effects of herbal drugs in fresh water fish [7]. Further, the fish blood with excellent cellular homogeneity (97% being erythrocytes) is considered ideal for comet assay experiments [7]. The use of comet assay has also proven in other studies, examining such topics as the acute and chronic genotoxicity of oxytetracycline in rainbow trout [22-24]. Consistent with a previous report, our results suggest that the pathologic and genotoxic effects of M. officinalis extract are linked to the dose and duration of exposure (Tables 1-3) [25]. However, we have not found a clear consensus on the toxic dose of M. officinalis extract in various aquatic animals. The mechanism of action for the toxicity of M. officinalis extract is not clearly established.

### CONCLUSION

The results revealed that the aqueous extract of M. officinalis, despite having medicinal properties, caused genotoxic and histopathologic damages on such vital organs as liver, kidneys, heart and spleen if consumed by O. mykiss fish at doses greater than 450 mg/kg. The extent of pathologic damage was non-linear and dependent on the dose and duration of exposure to the M. officinalis extract. To prevent or minimize the toxic effect, we recommend that the extract should be administered orally at doses below 450 mg/kg with long enough intervals to be safe to the fish. Further studies are required to identify other pathologic effects of M. officinalis on bodily organs and tissues of animals and humans. The authors are grateful to the management of the pools at Berkeh Tala-ee Farm in Urmia, Iran, for their collaboration and support in conducting this study. This article was extracted from the data of a Master's thesis project by the first author (Mitra Jafarpour) with a focus on microbiology, completed at Islamic Azad University, Urmia Branch, Urmia, Iran.

### **CONFLICT OF INTEREST**

There was no conflict of interest declared by the authors.

#### REFERENCES

1. Twarog S, Kapoor P. Protecting and Promotin TK: Systems, National Experiences and International Dimensions. United Nations [Internet] 2004;10. Available online at:

http://www.unctad.org/en/docs//ditcted10\_en.pdf.

- Kamdem JP, Adeniran A, Boligon AA, Klimaczewski CV, Elekofehinti OO, Hassan W, et al. Antioxidant activity, genotoxicity and cytotoxicity evaluation of lemon balm (Melissa officinalis L.) ethanolic extract: Its potential role in neuroprotection. Ind. Crops Prod. 2013;51:26-34. Available online at: http://dx.doi.org/10.1016/j.indcrop.2013.08.056.
- Amarowicz R, Naczk M, Shahidi F. Antioxidant Activity of Various Fractions of Non-Tannin Phenolics of Canola Hulls. J. Agric. Food Chem. 2000;48:2755-2759. Available online at: http://pubs.acs.org/doi/abs/10.1021/jf9911601.
- 4. Budzyńska A, Sadowska B, Lipowczan G, Maciąg A, Kalemba D, Różalska B. Activity of Selected Essential Oils against *Candida* spp. strains. Evaluation of New Aspects of their Specific Pharmacological Properties, with Special Reference to Lemon Balm. Adv. Microbiol. 2013;3:317-25. Available online at: http://www.scirp.org/journal/PaperInformation.aspx?Pape rID=34849&#abstract
- Birdane Y, Büyüjokuroglu M, Birdane F, Cemek M, Yavuz H. Anti-inflammatory and antinociceptive effects of *Melissa officinalis* L. in rodents. Rev. Med. Vet. 2007;158:75–81.
- de Carvalho NC, Corrêa-Angeloni MJF, Leffa DD, Moreira J, Nicolau V, de Aguiar Amaral P, et al. Evaluation of the genotoxic and antigenotoxic potential of Melissa officinalis in mice. Genet. Mol. Biol. 2011;34:290-297.
- Pratibha Singh, Anurag Dabas, Rashmi Srivastava, Naresh Sahebrao Nagpure ADS. No Title Evaluation of Genotoxicity Induced by Medicinal Plant Jatropha gossypifolia in Freshwater Fish Channa punctatus (Bloch). Turkish J. Fish. Aquat. Sci. 2014;14:421-428.
- 8. Kumar R, Nagpure NS, Kushwaha B, Srivastava SK, Lakra WS. Investigation of the genotoxicity of malathion to freshwater teleost fish channa punctatus (Bloch) using the micronucleus test and comet assay. Arch. Environ. Contam. Toxicol. 2010;58:123-130.
- 9. Christybapita D, Divyagnaneswari M, Dinakaran Michael R. Oral administration of Eclipta alba leaf aqueous extract enhances the non-specific immune responses and disease resistance of Oreochromis mossambicus. Fish Shellfish Immunol. 2007;23:840-852.
- 10. Salami M, Malek Mohammadi R, Roghani M. Melissa officinalis aqueous extract ameliorates 6hydroxydopamine-induced neurotoxicity in hemiparkinsonian rat. J Basic Clin Pathophysiol. 2014;23:7.
- 11. Namjoo A, Mirvakili M, Shirzad H, Faghani M. Biochemical, liver and renal toxicities of Melissa

officinals hydroalcoholic extract on balb/C mice. J. Herb. Med. Pharmacol. J. 2013;2:35-40. Available online at: http://www.herbmedpharmacol.com.

- 12. Matsumoto STSST, Mantovani MS, Malaguttii MIA, Dias AL, Fonseca IC, Marin-Morales MA. Genotoxicity and mutagenicity of water contaminated with tannery effluents, as evaluated by the micronucleus test and comet assay using the fish Oreochromis niloticus and chromosome aberrations in onion root-tips. Genet. Mol. Biol. 2006;29:148-158.
- 13. Brendler-Schwaab S, Hartmann A, Pfuhler S, Speit G. The *in vivo* comet assay: Use and status in genotoxicity testing. Mutagenesis. 2005;20:245-254.
- Scalon M, Rechenmacher C, Siebel A, Kayser M, Rodrigues M, Maluf S, *et al.* Evaluation of Sinos River water genotoxicity using the comet assay in fish. Brazilian J. Biol. 2010;70:1217-1222. Available online at: http://www.scielo.br/scielo.php?script=sci\_arttext&pid=S 1519-69842010000600011&lng=en&tlng=en.
- 15. Gibson-Corley KN, Olivier AK, Meyerholz DK. Principles for valid histopathologic scoring in research. Vet. Pathol. 2013;50:1007-1015.
- 16. Banaee M, Soleimany V, Nematdoost Haghi B. Therapeutic effects of marshmallow (Althaea officinalis L.) extract on plasma biochemical parameters of common carp infected with Aeromonas hydrophila. Vet. Res. Forum an Int. Q. J. 2017;8:145-153. Available online at: http://www.ncbi.nlm.nih.gov/pubmed/28785391%0Ahttp: //www.pubmedcentral.nih.gov/articlerender.fcgi?artid=P MC5524553.
- 17. Soleimany V, Banaee M, Mohiseni M, Nematdoost Hagi B, Mousavi Dehmourdi L. Evaluation of pre-clinical safety and toxicology of *Althaea officinalis* extracts as naturopathic medicine for common carp (Cyprinus carpio). Iran. J. Fish. Sci. 2016;15:613-629.
- Jafarpour M, Fard AN. The effects of aqueous extract of Melissa officinalis on some blood parameters and liver of Oncorhynchus mykiss. AACL Bioflux. 2016;9:748-758.
- Oncorhynchus mykiss. AACL Bioflux. 2016;9:748-758.
  19. Kurtović B, Teskeredžić E, Teskeredžić Z. Histological comparison of spleen and kidney tissue from farmed and wild European sea bass (*Dicentrarchus labrax L*). Acta. Adriat. 2008;49:147-154.
- 20. Agius C, Roberts RJ. Review of melano-macrophage centres and their role in fish pathology. J. Fish Dis. 2003;26:499-509.
- 21. Zoral MA, Ishikawa Y, Ohshima T, Futami K, Endo M, Maita M, *et al.* Toxicological effects and pharmacokinetics of rosemary (*Rosmarinus officinalis*) extract in common carp (*Cyprinus carpio*). Aquaculture. 2018;495:955-960. Available at: https://doi.org/10.1016/j.aquaculture.2018.06.048
- Nagarani N, Janaki Devi V, Kumaraguru A. Identification of DNA damage in marine fish *Therapon jarbua* by comet assay technique. J. Environ. Biol. 2012;33:699-703.
- Rodrigues S, Antunes SC, Correia AT, Nunes B. Rainbow trout (*Oncorhynchus mykiss*) pro-oxidant and genotoxic responses following acute and chronic exposure to the antibiotic oxytetracycline. Ecotoxicology. 2016;0–1. Available online at: http://dx.doi.org/10.1007/s10646-016-1746-3.
- Yaqin K. Ecotoxicological Assessment of Aquatic Genotoxicity Using the Comet Assay. HAYATI J. Biosci. 2006;13:124-130. Available online at: http://dx.doi.org/10.1016/S1978-3019(16)30305-9.
- Topal A, Oruc E, Altun S, Ceyhun SB, Atamanalp M. The effects of acute boric acid treatment on gill, kidney and muscle tissues in juvenile rainbow trout. J. Appl. Anim. Res. 2016;44:297-302. Available onlin at: http://dx.doi.org/10.1080/09712119.2015.1031784.